

Clinical Evaluation of Efficacy and Safety of Combined Topical Timolol and Oral Propranolol in Children with Infantile Hemangioma

Muntaha Abdul Hadi Mathkooor, Khalil I. Al- Hamdi, Abdulameer Abdulbari

College of Medicine, University of Basrah, Department of Medicine, Iraq

ABSTRACT

Objective: To evaluate the efficacy and safety of combined topical timolol and oral propranolol in treatment of infantile hemangioma.

Patients and methods: This prospective study was conducted in Basra teaching hospital in Basra, Iraq, where a total of 23 infants with 34 lesions of different types of hemangioma were included. All lesions were in proliferation phase. The infants' ages were less than one year. They were treated with topical timolol solution 0.5% combined with oral propranolol in a period of 12 weeks (8-16 weeks). The response to treatment was evaluated clinically by using hemangioma score and Visual analogue scale. All infants followed 4-12 months after cessation of drugs.

Results: By using hemangioma score system; the combined therapy showed that, 28 (82.4%) lesions showed excellent response, two (5.9%) showed good response, four (11.8%) showed fair response and none of the lesions showed poor response at end of 16 weeks. At the end of 4 months superficial hemangioma showed 100% reduction in their score, while the ulcerative hemangioma showed 94.7% reduction in their score while mixed hemangioma showed only 76.7% reduction in their scores. Complete resolution occurred in 50% of lesions after 4 months of treatment. Neither included infants developed serious side effects nor, any of the regressed hemangioma recur during the follow up.

Conclusion: Combined topical Timolol 0.5% solution and oral propranolol seems to be a well-tolerated, safe treatment option with a good to excellent responses. The most responsive type of hemangioma to this combination are the superficial and ulcerative types.

Key Words: Hemangioma, children, treatment, timolol, propranolol, outcome

Correspondence:

Dr. Abdulameer Abdulbari.
College of Medicine, University of Basrah, Department of Medicine, Iraq
E mail: drabd7@gmail.com

INTRODUCTION

Infantile hemangiomas are benign proliferations of endothelial tissue that represent the most common tumors arising in the neonatal period, they demonstrate a typical growth pattern characterized by early proliferation followed by gradual, spontaneous involution [1]. Many complications may occur in IH such as ulceration, airway obstruction, visual disturbance, cosmetic disfigurement, and systemic involvement, so the treatment of IH is frequently indicated in many cases [2]. Many treatments were used for IH but none of them is FDA approved except propranolol [3], despite of this truth, the proper dosage, mode of administration and long-term outcome still not standardized. The major

obstacles to treatment with systemic propranolol was the long duration, so introduction of other modality of treatment with systemic propranolol may shorten the duration of treatment of IH, ultimately improve the outcome. Topical timolol which is 4–10 times as potent as propranolol [4], added to systemic propranolol in treatment of IH in this study to achieve the above-mentioned issue.

PATIENTS AND METHODS

Study Design

A prospective clinical therapeutic study was conducted in Dermatology department at Basra Teaching hospital during the period from

Received: 29.01.2018,
Accepted: 20.03.2018
DOI: 10.5799/jcei.413049

August 2015 to the end of January 2017, where 23 infants with infantile hemangiomas were enrolled in this study; 22 of them were females and one was male. Their ages were less than one year. These infants presented with 34 lesions of hemangioma at different sites of their bodies.

Inclusion criteria

Every infant with infantile hemangioma and their ages less than one year.

Exclusion criteria

Any infant who has bronchial asthma, heart failure, heart block, diabetes mellitus, sinus bradycardia, hypotension, known allergy to beta-blockers, history of hypoglycemia, syndrome hemangioma and those, who took other modalities of treatment for infantile hemangioma.

Evaluation of the infants before treatment

All infant's parents were interviewed, and a detailed history of each patients was taken regarding age, sex, onset of hemangioma, location and size of lesions, previous cardiopulmonary disease, history of bronchospasm and history of hypoglycemia.

Physical examination was done by cardiologist for cardiopulmonary system. Heart rate, blood pressure, respiratory rate and body weight measured in each visit. Blood glucose, electrocardiogram, and abdominal ultrasound to assess hepatic hemangioma (for multiple hemangioma ≥ 5) are conducted for all infants.

All patient's parents were informed about the natural history of hemangioma, possible options of treatments and side effects of each of these options. In addition, they were told that their infants will be included in this study and how to give the drugs, what to watch on their infants and what are the possible side effects or signs that may appear on their infants and when to consult for re-checking.

Informed Consent were taken from all parents whose infants participated in the present study, in addition ethical approval was obtained from the local national ethical committee of the Arab board of Dermatology and Venereology.

Dose of propranolol and method of application of timolol

Oral propranolol in a dose of 1mg/kg/dose grinded and dissolved in water was taken in two divided doses and topical timolol 0.5% solution (eye drop) two time per a day were applied at a dose of 1 drop for each 1 cm² surface area of the lesion started after taking a photograph as a baseline and in each visit by camera of 8 Mega.

In addition, parents were educated about signs of hypoglycemia and encourage them to feed the infant before each dose and do not administer before bedtime without feeding, and first dose was taken in dermatology department under our observation.

The infants were checked monthly for 4 months. In each visit; the hemangiomas were examined regarding response to treatment (changes in color, size, consistency, and firmness of the hemangioma), body weight was measured to adjust the dose of propranolol side effects of propranolol was assessed (examination of cardiopulmonary system, heart rate, blood pressure, respiratory rates were measured in each visit).

Evaluation the response to treatment

The response to treatment was assessed clinically by interval at 4th weeks, 8th weeks, 12th weeks and at end of 16th weeks. The results were interpreted by two methods:

Hemangioma score [5]: This scoring system consists from five components: color, surface consistency, firmness, depth by ultrasound (not done so all lesions were scored 0) and organ involvement. In each visit we score the lesions and calculate the percentage of reduction in hemangioma score. The responses were categorized in to four groups as the following:

- Poor response: if the reduction in hemangioma score range from 25% or less regression).
- Fair response: reduction in hemangioma score range from 26%-50%.
- Good response: reduction in hemangioma score range from 51%-75%.
- Excellent response: reduction in hemangioma score range from 76%-100%.

Visual analogue scale [6]: The results were categorized into three classes compared with the baseline photographs by 2 independent dermatologists.

These are:

- class 1: ineffective, i.e. the lesion continues to grow.
- class 2: controlled growth, i.e. the lesion stopped growing and showed no significant change in size or color.
- class 3: promoted regression, i.e. the lesion became smaller, and lighter in color.

The regression rate represents the percentage of cases in class 3 results, while the efficacy rate represented the percentage of cases in class 2 and class 3 results.

Statistical analysis

Results were presented in numbers, percentages, mean values \pm SD, and ranges. Data statistically analyzed by using Kruskal-Wallis analysis of variance test by the statistical package for social sciences (SPSS software v.20) and statistical significance was set at $P < 0.05$.

Topical Timolol and Oral Propranolol in Infantile Hemangioma

Table 1. Hemangioma score [5]

Component	Quality	Score
Color of hemangioma	Bright Red	2
	Pale	1
	Skin Color	0
Surface consistency	Markedly Raised	2
	Raised	1
	Flat	0
Firmness	Firm	2
	Softer	1
	Not Firm or Much Softer	0
Depth if ultrasound is performed; otherwise 0	Maximal (90-100%)	2
	Less (50-89%)	1
	No Depth or Less Deep (<50%)	0
Organ involvement	Functional Limitation	7
	Impending Functional Limitation	4
	None	0
Total score		0-15

RESULTS

Demographic data

Patients' demographic data was summarized in Table 2. There were 23 infants 22 female and 1 male, their ages range between 1-12 months, the mean of their age was 4.26 ± 1.76 months. About 34 lesions were located at different parts of their bodies, these were 11 superficial (32.4%) type, 18 mixed (52.9%) and 5 ulcerative type (14.7%). None of these infants received any treatment for hemangioma before.

Table 2. Demographical data of patients and lesions before treatment.

Category	Subcategory	Number	%
Age	Less Than Six Months	31	91.2
	More Than Six Months Up to One Year	3	8.8
	Sex	Male	1	2.9
Sex	Female	22	97.1
	Type of Hemangioma	Superficial	11	32.4
Mixed		18	52.9
Ulcerative		5	14.7
Site	Head and Neck	20	58.8
	Trunk	6	17.6
	Extremities	7	20.6
	Genitalia	1	2.9

Response to treatment according hemangioma score system.

Reduction in the mean score of hemangioma in subsequent visits throughout the study

Statistical analysis showed that treatment of infantile hemangioma with combination of oral propranolol and topical timolol achieved responses in 100% of this series (34/34). The mean of hemangioma score before treatment was 5.73 ± 1.33 , and it was reduced to 0.79 ± 1.008 at end of trial. These results indicated that involution of hemangioma was statistically significant ($p < 0.05$) (Table 3).

Table 3. Reduction in the mean score of hemangioma at 4, 8, 12 and end of 16 weeks of treatment

Duration	Mean of score \pm SD
Base line	5.73 ± 1.33
4 weeks	2.91 ± 0.83
8 weeks	1.97 ± 1.26
12 weeks	1.23 ± 1.18
16 weeks	0.79 ± 1.008

P value < 0.05

Figure 1. Hemangioma score before treatment, at 4 weeks, 8 weeks, 12 weeks and at the end of 16 weeks



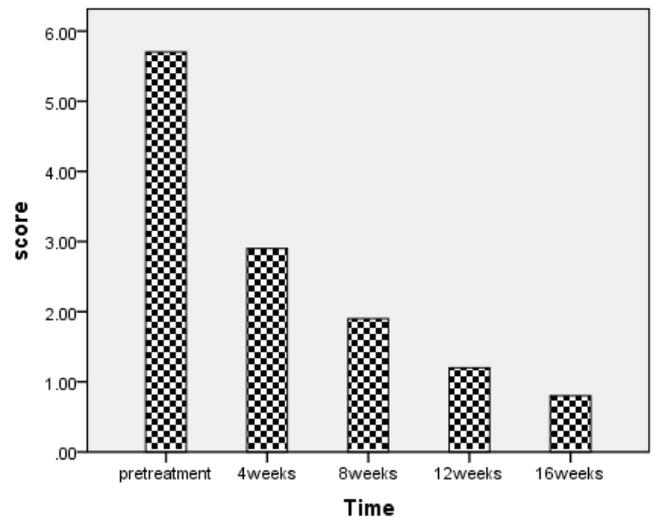

Early clinical response occurred within the first 4 weeks of treatment as 6 lesions (17.6%) showed good response, 26 lesions (76.5%) showed fair response, 2 lesions (5.9%) showed poor response and none of them show excellent response. During the following clinical evaluation visits, a significant continuous reduction in scores occurred.

At end of 16 weeks, out 34 lesions of hemangioma, 28 (82.4%) lesions showed excellent response, two (5.9%) showed good response, four (11.8%) showed fair response and none of the lesions showed poor response (Table 4).

Topical Timolol and Oral Propranolol in Infantile Hemangioma

Table 4. Percentage of reduction in hemangioma score at 4th, 8th, 12th and 16th weeks

Response	4 weeks		8 weeks		12 weeks		16 weeks	
	n	%	n	%	n	%	n	%
Poor	2	5.9	-	-	-	-	-	-
Fair	26	76.5	18	52.9	7	20.6	4	11.8
Good	6	17.6	6	17.6	7	20.6	2	5.9
Excellent	-	-	10	29.4	20	58.8	28	82.4
Total	34	100	34	100	34	100	34	100

In this study ;the average period of treatment was 3 months (2-4 months) where complete regression(score= 0) was observed in 8 lesions (23.52%) after 2 months of treatment, 5 lesions (14.7%) after 3 months of treatment and 4 lesions (11.76%) showed complete regression at end of 4 months of treatment, so total lesions which showed complete regression were 17 lesions (50%) as showed in Table 5.

Table 5. Complete regression of infantile hemangioma throughout the study

Visits	Number of Complete Regression	%
4 weeks	-	-
8 weeks	8	23.52
12 weeks	5	14.7
16 weeks	4	11.76
Total	17	50

Response to treatment according to types of the hemangioma

At end of 4 weeks ulcerative hemangioma showed 59.45% reduction in their score, the superficial hemangioma showed 50.65% while mixed hemangioma showed only 44.40% reduction in their score.

Ulcerative hemangioma showed rapid reduction in score from the first month of treatment and start to change to skin color from center of ulcer to the periphery of the lesion.

At end of 16 weeks superficial hemangioma showed 100% (excellent response) reduction in their score, while the ulcerative hemangioma showed 94.7% (excellent response)reduction in their score and mixed hemangioma showed only 76.7% reduction in their scores(good response). There is no significant difference in response to treatment between ulcerative and superficial types at end of 16 weeks of treatment, while there is significant statistical difference between the two former types and the mixed type (p<0.05) (Table 6).

Table 6. Response to treatment regarding the types of hemangioma (percentage of reduction in mean of score)

Visits	Superficial %	Mixed %	Ulcerative %
4 weeks	50.65	44.40	59.45
8 weeks	74.34	52.88	89.18
12 weeks	96.08	65.08	91.89
16 weeks	100	76.7*	94.7

*Significant difference p<0.05

At 8 weeks Complete regression was shown in 8 of lesions; 5 of them were superficial type (45% of superficial lesions which were 11 lesions) and 3 lesions were ulcerative type (60% of lesion which were 5). And at 12 weeks another 4 lesions of superficial type were showed complete resolution, and one of lesion from mixed type was showed complete regression (5.5% of mixed type which were 18 lesions). At end of 16 weeks all superficial lesions were showed complete regression (100%), and another two lesions of mixed type showed complete regression (16.6% from mixed type which were 18 lesion) (Table 7).

Table 7. Complete regression regarding types of hemangioma

Visits	Types of Hemangioma								
	Superficial			Mixed			Ulcerative		
	Total n	Regression n	%	Total n	Regression n	%	Total n	Regression n	%
4 weeks	11	-	-	18	-	-	5	-	-
8 weeks	11	5	45.5	18	-	-	5	3	60
12 weeks	11	4	36.4	18	1	5.5	5	-	-
16 weeks	11	2	18.2	18	2	11.1	5	-	-
Total	11	11	100	18	3	16.6	5	3	60

Response to treatment according to the age of infants

There is no statistically significant between the response to treatment in the infant whose ages were less than 6 months and those whose ages were more than 6 months (P=0.16) (Table 8).

Response to treatment according visual analogue scale

Response to treatment was assessed by two independent dermatologists who classified the lesions according VAS in each visits: in the first visit 4 lesions (11.8) were classified as class 1 (ineffective, i.e. the lesion continued to grow), 9 lesion (26.5%) were classified as class 2 (controlled growth, i.e. the lesion stopped growing and showed no significant change in size or color) and 21 lesions (61.8%) were classified as class 3 (promoted regression, i.e. the lesion became smaller and lighter in color). At the end

of 16 weeks of treatment none of the lesions were classified as class 1, 2 lesions (5.9%) were classified as class 2 and 32 lesions (94.1%) were classified as class 3 which is highly statistically significant (Table 9) (Picture 1 and 2).

The regression rate is 94.1% (percentage of cases with class 3). The efficacy rate is 100% (percentage of cases with class 2 and class 3).

Satisfaction to treatment

At end of 16 weeks of treatment the satisfaction of infants' parents assessed to each lesion separately; it was about 27 (79.4%) were fully satisfied, 5 (14.7%) partially satisfied and 2 (5.9%) not satisfied to treatment (Table 10).

Table 8. Response to treatment in relation to ages of infants

Age	Visits							
	4 weeks		8 weeks		12 weeks		16 weeks	
	n	%	n	%	n	%	n	%
Less than six months	31	48.4	31	65.1	31	77.9	31	85.6
More than six months	3	53.3	3	77.8	3	94.4	3	100
Total	34		34		34			

Table 9. Response to treatment assessed by visual analogue scale

Visits	Class 1 Ineffective		Class 2 Stopped Growth		Class 3 Promoted Regression		Total	
	n	%	n	%	n	%	n	%
	4 weeks	4	11.8	9	26.5	21	61.8	34	100
8 weeks	0	0	9	26.5	25	73.5	34	100
12 weeks	0	0	4	11.4	30	88.2	34	100
16 weeks	0	0	2	5.9	32	94.1	34	100

Table 10. Satisfaction to treatment

Satisfaction of Parents to Treatment	n	%
Not Satisfied	2	5.9
Partially Satisfied	5	14.7
Fully Satisfied	27	79.4
Total	34	100

Side effects to treatment: Out of 23 patients; 2 patients (8.6%) developed side effects, including agitation in one infants and the other developed cold extremities. None of lesions showed evidence of recurrence after cessation of treatment for 4-12 months of follow up.

DISCUSSION

Infantile hemangioma [IH] is the most common benign vascular tumors in infancy [1]. It is a cause of parental discomfort and anxiety. It has un predictable outcome regarding their size, cosmetic disfigurement and other complications, so the treatment of IH is frequently indicated in many cases [2]. In our study the indications for treatment were a fearing from disfigurement, threatened interference with vital functions and skin ulcerations.

Many treatment modalities were used for IH but none of them is FDA approved except propranolol [3], despite of this truth, the proper dosing, mode of administration and long-term outcome still not standardized.



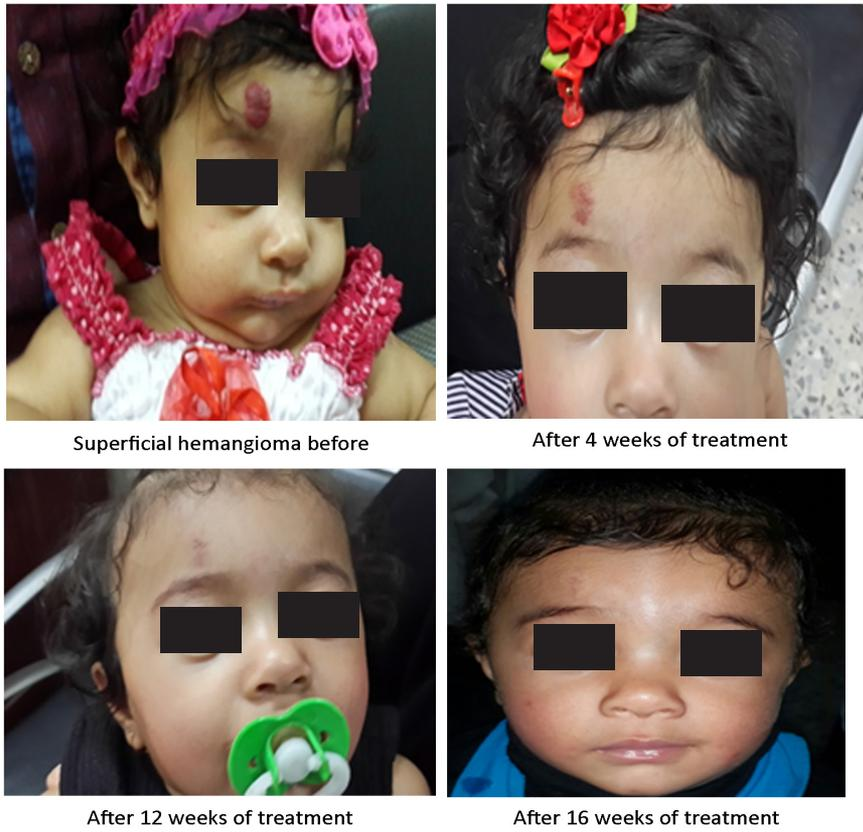

Picture 1. Appearance of superficial hemangioma at fourth, 12th, and 16th weeks



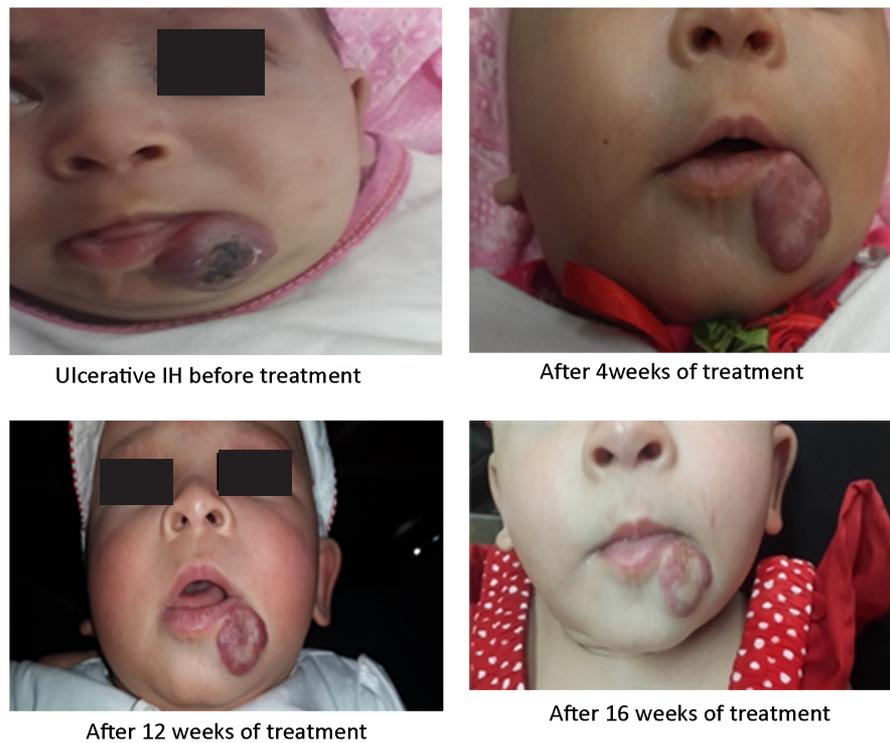

Picture 2. Appearance of ulcerative hemangioma at fourth, 12th, and 16th weeks of treatment

The average period of treatment of IH with propranolol was about 6.4 months [range 1 week-15 months] in a systematic review of 1264 child in 41 studies [6]. The major obstacles to treatment with systemic propranolol was the long duration, which made the compliance of parent to treatment was poor, introduction of other modality of treatment with systemic propranolol may shorten the duration of treatment of IH, ultimately improve the outcome of treated hemangioma and it may increase of infant's parent's compliance to drug.

Topical timolol which is 4–10 times as potent as propranolol [4], added to systemic propranolol in treatment of IH in this study to achieve the above-mentioned issue.

The age of infants who were included in this study was less than 12 months. This was done in order to solidify the results of the study, since hemangiomas has their maximum rate of growth during the first year of life after which it starts to involute during the next few years [1], that is why the present study is conducted to include infants in their first year of life, i.e, where IH is in it is proliferative phase and any regression will be attributed to the effect of drug rather than to the natural history of hemangioma.

In this study; the average period of treatment was 3 months [2-4 months] which is shorter than that of the above-mentioned studies. At end the of 4 months of combined therapy 82.4% of lesions showed excellent response [76-100% reduction in their score] which is higher than that reported in other study which use systemic propranolol alone where the excellent response was 76.7% [8].

On the other hand, the regression and the efficacy rates in this study was 94.1%, 100%, respectively. These results were higher than a similar study done in China which, followed VAS and use timolol alone. The regression rate in the Chinese study was 56.4% and the efficacy rate was 92.1% despite the frequency of application was three times daily [6] instead of twice application which was used in the present study.

Ulceration represented the most common complication of IH and it occurs in up to 10% of them [9]. As resolution may not occur spontaneously for several months, so a physician should take an active approach to treating the ulcers [2]. Oral propranolol has been used successfully in this setting [10,11], it showed gradual re epithelization of ulceration [8] although not all ulcerated hemangiomas respond and some may even worsen [12]. In the present study where combined treatment were used, the fastest types of hemangioma responding to treatment was the ulcerative type, where the percentage of reduction in their scores at end of 4 weeks of treatment was 59.45% while the superficial hemangioma showed 50.65% and mixed hemangioma showed only 44.40% reduction in their score in same period of treatment.

Ulcerative hemangioma showed rapid reduction in score from the first month of treatment and start to change to skin color from the center of ulcer to the periphery of the lesions, this finding may be due to rapid and direct action of topical timolol solution which may result in enhancement of the re-epithelization

of ulcerative lesion, this action will strengthen the effect of systemic propranolol that has been mentioned above, so lead to faster and more better outcome than the using any one of these drugs separately in previous studies [8,13]. Despite systemic absorption of topical timolol has been reported [14] but it was low, these make the caution from using of topical timolol with oral propranolol is less need except for large IH or large ulcerative one.

At end of the study no significant difference between percentage of reduction in the score of ulcerative and superficial types which were showed 94.7% and 100% respectively; this may be due to return most of ulcerative surface of hemangioma to normal skin with time where the effect of topical timolol is going to be similar in two conditions, in addition to that the mixed type of hemangioma showed only 76.7% percentage of reduction in their sore, this is may be due to deep component of this type where the direct action of Timolol is supposed to be less than the ulcerative and superficial type.

Moreover, this study showed that all superficial hemangiomas were regressed completely leaving only trace or just minimal telangiectasia, while 60% of ulcerative type showed complete regression, 16.6% only showed complete regression in mixed type.

Complete regression was reported in 50% of the lesions at end of this study (i.e. 16 weeks), which is higher than other study that used oral propranolol alone where complete regression was reported only in 14.5% despite longer duration of treatment which was 6 months as average [15].

Complete regression in superficial types of IH in the present study was 100% at end of 4 months of treatment of combined therapy. These results are much higher than that of other study which used only topical timolol for the same period where complete regression was only 11.88% [6].

There was no statistically significant difference between the response to treatment in the infant whose ages were less than 6 months and those who were older, this result is consistent with that of other study [8] where the treatment started during the first year of life.

In this study none of patients developed serious side effects that was reported in other studies [16,17,7]. This probably attributed to the information that were given by researcher to the parents regarding methods of drug intake and warning signs of any possible side effects and method of avoiding them, in addition to strict follow up of patients directly or by conducting their parents by telephone.

On the other hand, none of the lesions in present study showed evidence of recurrence after cessation of treatment during follow up period 4-12 months, in contrast to that of other studies which reported recurrence of IH after cessation of treatment [1, 15,18] this is probably due to double effects of both these beta blockers on IH.

Approximately 94% of infant's parent were fully or partially satisfied to results of treatment, which is considered as another indicator for efficacy of treatment.

Lastly, fear of parents from using oral propranolol which is a well-known beta blocker commonly used for cardiovascular diseases, limit or decrease the number of patients who were enrolled in this study.

In conclusion, combined topical Timolol 0.5% solution and oral propranolol in a dose 1mg /kg/ dose in equal two divided doses after feeding seems to be a well-tolerated, safe treatment option with excellent to good responses in treatment of IH. Although, this combination is effective treatment for all types of hemangioma, but it showed more effectiveness in superficial and ulcerative type in average period of treatment about 3 months. Combined therapy is recommended as an alternative to systemic β -blockers or topical timolol alone to shorten the duration of treatment thereby decrease side effects of drug and improved the compliance of infant' parents for continuous the treatment and to reach to better outcome.

Conflict of Interests: The authors declare that they have no conflict of interest.

Financial Disclosure: No financial support was received.

REFERENCE

- Haggstrom AN, Garzon MC. Infantile hemangioma. in *Dermatology*, Editors, Bologna JL, Jorizzo JL, Shchaffer JV. 3rd ed. Saunders-Elsevier; inc.2012;103,1691-1707.
- James WD, Berger TG, Elston DM. *Dermal and Subcutaneous Tumors*, in: *Andrew Diseases of The Skin Clinical Dermatology*. 11th ed. Elsevier Inc. 2011;28:574-619.
- FDA OKs Propranolol Hydrochloride for Infantile Hemangioma. Medscape. Mar 17, 2014 <http://www.medscape.com/viewarticle/822115> [accessed at 26/11/2016].
- McMahon P, Oza V, Frieden IJ. Topical timolol for infantile hemangiomas: putting a note of caution in 'cautiously optimistic'. *Pediatr Dermatol* 2012;29:127-30.
- Talaal AA, Elbasiouny MS, Elgendy DS, Elwakil TF. Propranolol treatment of infantile hemangioma: clinical and radiological evaluations. *J Pediatr Surg* 2012;47:707-14.
- Yu L, Li S, Su B, et al Treatment of superficial infantile hemangiomas with timolol: Evaluation of shortterm efficacy and safety in infants. *J Exp Therap Med*. 2013;6:2-7.
- Marqueling AL, Oza V, Frieden IJ, Puttgen KB. Propranolol and infantile hemangiomas four years later: a systematic review. *Pediatr Dermatol* 2013;30:182-91.
- Al-Hamdi K, Zainab Al-Khaledy Z, Al-Amiry A. Clinical evaluation of the oral propranolol efficacy and safety in the treatment of infantile hemangioma. *Int J Med Pharm Sci* 2015;5:85-98.
- Chamlin SL, Haggstrom AN, Drolet BA, et al. Prospective study of ulcerated hemangiomas. *J Pediatr*. 2007;151:684-9.
- Sans V, de la Roque ED, Berge J, et al. Propranolol for severe infantile hemangiomas: follow-up report. *Pediatrics*. 2009;124:e423-31.
- McGee P, Miller S, Black C, Hoey S. Propranolol for infantile hemangioma: A review of current Dosing Regime in a Regional Paediatric Hospital. *Ulster Med J* 2013;82:16-20.
- Michel JL, Patural H. Response to oral propranolol therapy for ulcerated hemangiomas in infancy *Arch Pediatr*. 2009;16:1565-8.
- Al-Hazim M, Al-Saady SJJ. Topical timolol in treatment of infantile hemangioma, thesis was submitted in partial fulfillment for certification by the Arab Board of medical Specialization in dermatology and venereology 2014.
- Weibel L, Barysch MJ, Scheer HS, et al. Topical Timolol for infantile hemangiomas: Evidence for efficacy and degree of systemic Absorption. *Pediatr Dermatol* 2016;33:184-90.
- Schupp CJ, Kleber JB. Propranolol therapy in 55 infants with Infantile hemangioma: Dosage, duration, adverse effects, and outcome. *Pediatr Dermatol*. 2011;28:640-4.
- Lawley LP, Siegfried E, Todd JL. Propranolol treatment for hemangioma of infancy: risks and recommendations. *Pediatr Dermatol*. 2009;26:610-14.
- Frieden IJ, Drolet BA. Propranolol for infantile hemangiomas: promise, peril, pathogenesis. *Pediatr Dermatol*. 2009;26:642-4.
- Tan S, Itinteang T, Leadbitter P. Low-dose propranolol for infantile hemangioma. *J Plast Reconstr Aesthet Surg* 2010;2: 142-6.